



DR. TU ANH DUONG (Orcid ID : 0000-0003-2221-9903)

PROF. JEAN DAVID BOUAZIZ (Orcid ID : 0000-0002-4993-2461)

DR. MARIE MARIE JACHET (Orcid ID : 0000-0001-5286-9689)

DR. CHARLES VELTER (Orcid ID : 0000-0002-7270-3886)

Article type : Letter to Editor

Vascular skin symptoms in COVID-19: a french observational study

JD Bouaziz¹, MD, PhD; T Duong², MD, PhD; M Jachiet¹, MD; C Velter^{1,2}, MD, PhD; P Lestang⁴, MD; C Cassius¹, MD; A Arsouze¹, MD; E Domergue Than Trong⁴, MD; M Bagot¹, MD, PhD; E Begon³, MD; L Sulimovic^{1,4,5}, MD; M Rybojad, MD¹

¹Dermatology Department and Paris University, Saint-Louis Hospital, Paris, France

²Dermatology Department, Henri Mondor hospital, Créteil, France

³Dermatology Department, Renée Dubos hospital, Pontoise, France

⁴On behalf of the SNDV (syndicat national des dermatologues-vénérologues)/Corona group

⁵President of the SNDV (syndicat national des dermatologues-vénérologues)

Corresponding author:

Jean David Bouaziz

Hôpital Saint Louis

Phone number: + 33 1 53 72 46 80. Fax number: + 33 1 42 49 46 48.

e-mail: jean-david.bouaziz@aphp.fr

Word count: 572; 1 figure.

Keywords: COVID-19, livedo, chilblain, purpura, vasculitis, thrombosis

No conflict of interest.

This article has been accepted for publication and undergone full peer review but has not been through the copyediting, typesetting, pagination and proofreading process, which may lead to differences between this version and the [Version of Record](#). Please cite this article as [doi: 10.1111/JDV.16544](https://doi.org/10.1111/JDV.16544)

This article is protected by copyright. All rights reserved

Coronavirus 19 (COVID-19) was declared as a pandemic viral infection by the World Health organization on March 11th 2020. Usual clinical manifestations of COVID-19 infection include fever, fatigue, myalgia, headache, diarrhea, dry cough, dyspnea that may lead to acute respiratory distress syndrome and death (1). Skin symptoms of COVID-19 have been poorly described but may include erythematous rash, urticaria and chicken pox like lesions (2-7). Angiotensin-converting enzyme 2 (ACE2) is a cellular receptor for COVID-19. This peculiar mode of entry of COVID-19 in human cells induces angiotensin II accumulation. Angiotensin II excess may contribute to acute lung injury and vessel dysfunction such as vasoconstriction, vascular permeability and abnormal myocardial remodeling (8). Vascular skin lesions during COVID-19 infection have never been described to date. We performed a retrospective observational nationwide study of skin lesions encountered during COVID-19 epidemy in France from march 18th to april 6th 2020 in an ambulatory setting of French dermatologists (national union of French dermatologists and venereologists, *SNDV*) and in 2 hospitals (Saint Louis hospital, Paris and René Dubos hospital, Pontoise, France). All 14 patients reported had formerly proved COVID-19 infection using PCR on samples collected using nasopharyngeal swabs. Skin symptoms started a few days after first COVID-19 general symptoms unless specified in the Figure legend. All patients gave their informed consent for publication of their clinical pictures. Inflammatory lesions were reported in 7 patients: exanthema (n=4), chicken pox like vesicles (n=2), cold urticaria (n=1) as already reported (2-7). Vascular lesions were reported in 7 patients: violaceous macules with “porcelain-like” appearance (n=1, Figure 1A), livedo (n= 1, Figure 1B), non-necrotic purpura (n=1, Figure 1 C), necrotic purpura (n=1, Figure 1D), chilblain appearance with Raynaud’s phenomenon (n=1, Figure 1E), chilblain (n=1, Figure 1F), eruptive cherry angioma (n=1, Figure 1G). Forty other patients with chilblain lesions were reported by the *SNDV* but their PCR for COVID-19 detection was either negative (n=6) or not performed (n=34). The pathophysiology of these lesions is unclear but may include immune dysregulation, vasculitis, vessel thrombosis or neoangiogenesis. Infected COVID-19 patients with severe respiratory distress have an increased risk of pulmonary embolism (9) suggesting a hypercoagulable state of these patients. Seven patients with acro-ischemia (toe cyanosis, skin bulla and gangrene) and

frequent disseminated intravascular coagulation (4 patients) have been reported during COVID-19 epidemic in Wuhan (China)(10). A well-described case of antiphospholipid syndrome has been recently published (11). Chilblain “like lesions” in our study had clinical similarities with digital changes observed in type 1 interferonopathies such as Aicardi-Goutières syndrome and STING-associated vasculopathy with onset in infancy that includes skin and pulmonary manifestations. Importantly, French dermatologists belonging to the *SNDV* reported numerous chilblain lesions in persons in close contact with COVID-19+ patients without COVID-19 PCR confirmation and without general symptoms of COVID-19 infections which raises 3 hypotheses: these chilblain lesions may: i/ be due to another confounding factor than COVID-19, ii/ be due to a post viral immunological reaction in asymptomatic forms of COVID-19, iii/ represent a skin presentation of COVID-19 infection in a subgroup of patients with peculiar immune anti-viral response. As isolated sudden onset anosmia was recently described as a symptom highly suggesting COVID-19 infection (12), eruptive chilblain lesions during spring and containment may be a new symptom revealing a pauci-symptomatic COVID 19 infection. The inclusion of our patients was declarative which did not allow us to analyze the frequency of vascular skin lesions in COVID-19 affected patients. Nonetheless, clinicians should be aware of these skin symptoms to optimize COVID-19 detection and quarantine procedures. Prospective study with skin biopsies, serological and PCR analysis of COVID-19 suspected patients with vascular skin symptoms are warranted in order to understand the pathophysiology and the prognosis of such vascular skin lesions.

References

- 1: Huang C et al. Clinical features of patients infected with 2019 novel coronavirus in Wuhan, China. *Lancet*. 2020 Feb 15;395(10223):497-506. doi: 10.1016/S0140-6736(20)30183-5.
- 2: Recalcati S. Cutaneous manifestations in COVID-19: a first perspective. *J Eur Acad Dermatol Venereol*. 2020 Mar 26.
- 3: Mahé A et al. A distinctive skin rash associated with Coronavirus Disease 2019 ? *J Eur Acad Dermatol Venereol*. 2020 Apr 15.
- 4: Estébanez A et al.. Cutaneous manifestations in COVID-19: a new contribution. *J Eur Acad Dermatol Venereol*. 2020 Apr 15.
- 5: Su CJ, Lee CH. Viral exanthem in COVID-19, a clinical enigma with biological significance. *J Eur Acad Dermatol Venereol*. 2020 Apr 15.
- 6: Mungmungpantipantip R et. , COVID-19 and Cutaneous manifestations. *J Eur Acad Dermatol Venereol*. 2020 Apr 15.
- 7: Henry D, Ackerman M, Sancelme E, Finon A, Esteve E. Urticarial eruption in COVID-19 infection. *J Eur Acad Dermatol Venereol*. 2020 Apr 15.
- 8: Vaduganathan M, Vardeny O, Michel T, McMurray JJV, Pfeffer MA, Solomon SD. Renin-Angiotensin-Aldosterone System Inhibitors in Patients with Covid-19. *N Engl J Med*. 2020 Mar 30.
- 9: Jianpu Chen et al, Findings of acute pulmonary embolism in COVID-19 patients, *Lanc Infect Dis*, 2020.
- 10: Zhang Y et al. [Clinical and coagulation characteristics of 7 patients with critical COVID-2019 pneumonia and acro-ischemia]. *Zhonghua Xue Ye Xue Za Zhi*. 2020 Mar 28;41(0):E006.
- 11: Zhang Y et al. Coagulopathy and Antiphospholipid Antibodies in Patients with Covid-19. *N Engl J Med*. 2020 Apr 8.
- 12: Gane SB et al. Isolated sudden onset anosmia in COVID-19 infection. A novel syndrome? *Rhinology*. 2020 Apr 2.

Figure Legend

Figure 1. Clinical features of COVID-19+ patients with skin vascular symptoms A: violaceous macules with porcelain appearance in a patient in intensive care unit for respiratory distress. B: livedo of the trunk with chest pain and cough. C: violaceous macule and Raynaud's phenomenon 10 days after fever and cough. D: necrotic purpura in a patient treated with leflunomide and systemic steroids for rheumatoid arthritis. E: chilblain appearance and Raynaud's phenomenon in a patient with anosmia, fever and cough. F: chilblains in a patient with cough. G: eruptive cherry angioma 21 days after COVID-19 healing of clinical symptoms

Acknowledgements: we are fully grateful to all french dermatologists belonging to the SNDV/corona task force for their great help and for sharing their clinical experience. We also thank the SNDV non-medical staff for their great help. The patients in this manuscript have given written informed consent to the publication of their case details.

Funding/support: none.

Financial disclosure: none reported.



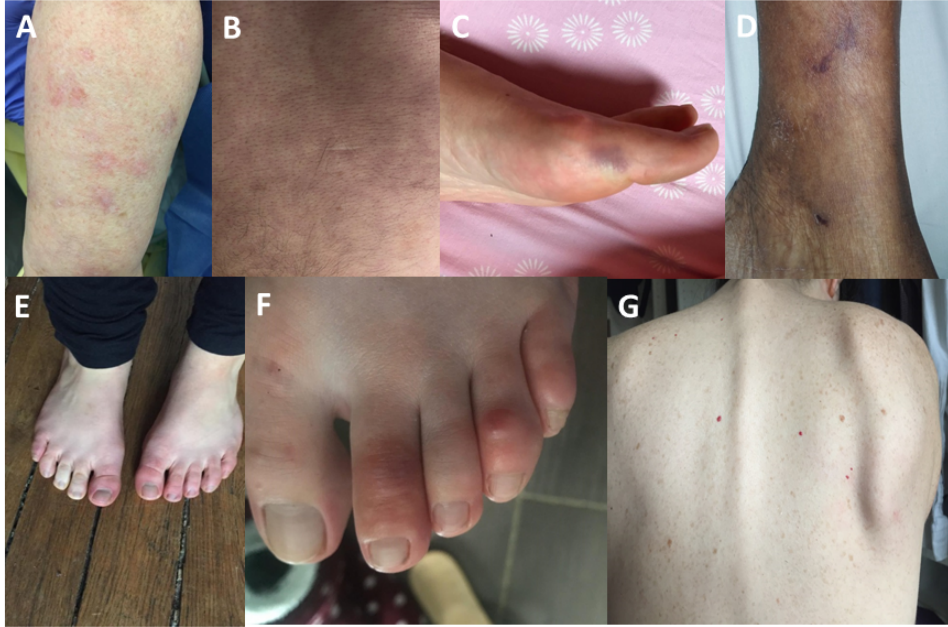

jdV_16544_f1.tif